



# ALPHA UHAI BORA LABS

## COMPREHENSIVE MEDICAL FITNESS

September 19, 2025

|                              |                                         |                  |
|------------------------------|-----------------------------------------|------------------|
| Name: KASIAN MACHARIA NJORGE | Age: 35 Years                           | Gender: MALE     |
| Passport No/I'D: AK1628505   | Nationality: KENYAN                     | Height: 5ft6inch |
| Comprehensive History        | Weight: 63kg                            |                  |
| Past medical History         | NORMAL                                  | Skin: NORMAL     |
| Vital Sign: Normal           | Blood Pressure: 114/62mm/Hg Pr. 90B/Min |                  |

## LABORATORY TEST REPORT

### Blood

| Test         | RESULT                   |
|--------------|--------------------------|
| HIV TEST     | NEGATIVE                 |
| HBsAg        | NEGATIVE                 |
| Malaria Test | No Malaria parasite seen |
| HCV          | NEGATIVE                 |
| HAV          | NEGATIVE                 |
| VDRLEST/TPHA | NEGATIVE                 |
| R.B. S       | 5.4Mmol/L                |
| L.F. T       | NAD                      |
| CREATININE   | 1.2mg/dl                 |
| UREA         | 14mg/dl                  |
| TYPHOID      | NON-REACTIVE             |

### BLOOD PICTURE

| TEST             | RESULT | N. RANGE | UNIT                |
|------------------|--------|----------|---------------------|
| Hemoglobin       | 14.0   | 12-18    | g/dl                |
| White cell count | 7.5    | 4.8-10.8 | 10 <sup>9</sup> /L  |
| Red Cell Count   | 4.7    | 4.2-5.4  | 10 <sup>12</sup> /L |
| PCV              | 44     | 37-47    | %                   |
| MCV              | 79     | 77-95    | fl                  |
| MCH              | 32.6   | 26-33    | Pg                  |
| MCHC             | 32.1   | 32-36    | g/dl                |
| ESR              | 4      | 1-10     | Mm/hr               |
| Neutrophils      | 61     | 50-70    | %                   |
| Lymphocytes      | 32     | 25-40    | %                   |
| Monocytes        | 4      | 3-8      | %                   |
| Eosinophil       | 3      | 1-4      | %                   |
| Basophils        | 0.2    | 0-1      | %                   |

### URINE

|                 |                  |          |
|-----------------|------------------|----------|
| Macroscopy      | Color            | Amber    |
|                 | Appearance       | Clear    |
| Urine Chemistry | Sugar            | Negative |
|                 | Albumin          | Negative |
|                 | S. G             | 1.010    |
|                 | Protein          | Nil      |
|                 | leucocytes       | Nil      |
|                 | P.H              | 7.0      |
| DEPOSIT         |                  |          |
|                 | Pus Cell         | Nil      |
|                 | Epithelial Cells | Nil      |
|                 | Yeast Cells      | Nil      |
|                 | Cast             | Nil      |
|                 | Crystal          | Nil      |
|                 | Bilharziasis     | Negative |

*Note: Only accepted If Original  
And not photocopy/scan  
Lab In charge Sign & Stamp*

CONCLUSION: MEDICALLY FIT TO WORK

SIGNED: .....



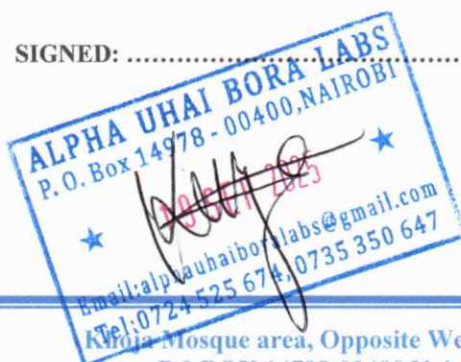

Mosque area, Opposite Westlands Stage, Email: [alphauhaiboralabs@gmail.com](mailto:alphauhaiboralabs@gmail.com)  
P.O BOX 14798-00400 Nairobi Kenya, Tel: +254735350647, +254724525674



## consolidated diagnostic imaging centre

3rd floor, veteran house, Moi Avenue. P.O. BOX 26123-00100 Nairobi. Tel 0722456758, 0771852414

Email: cdiagnosticcentre1@gmail.com. Website: www.cdic.kbo.co.ke

### Patient Information

**Patient Name:** KASIAN  
MACHARIA  
NJORGE  
**DOB:**  
  
**Patient ID:** 9117-25  
**Gender:** M

### Study information

**Study date:** 19 Sep 2025, 10:01:55 EAT  
**Description:**  
**Referring clinician :**

### REPORT

#### Chest Radiograph

##### **Findings:**

The cardiac size and contours are normal.

CTR is 9;30

The lung fields are well expanded and clear.

No hilar or mediastinal lesions seen.

Costophrenic and cardiophrenic angles are sharp.

Thoracic bony cage and soft tissues are normal.

#### **CONCLUSION: Normal chest Radiograph.**

Electronically signed by:

Dr Kennedy Ngoseywe  
Consultant Radiologist

19 Sep 2025, 11:56:51 EAT

DR. KENNEDY NGOSEYWE  
MBChB, MMED (RADIOLOGY)  
P. O. Box 26123 - 00100.  
NAIROBI  
Tel: 020-2217505 / 0722 456 758  
REG No. A5117