



ALPHA UHAI BORA LABS

COMPREHENSIVE MEDICAL FITNESS

October 21, 2025

Name: BERNARD CHEGE GITAU	Age: 36 Years	Gender: MALE
Passport No/I'D: AK1835241	Nationality: KENYAN	Height: 5ft3inch
Comprehensive History	Weight: 68kg	
Past medical History	NORMAL	Skin: NORMAL
Vital Sign: Normal	Blood Pressure: 136/80mm/Hg Pr. 83B/Min	

LABORATORY TEST REPORT

Blood

Test	RESULT
HIV TEST	NEGATIVE
HBsAg	NEGATIVE
Malaria Test	No Malaria parasite seen
HAV	NEGATIVE
HCV	NEGATIVE
VDRL TEST/TPHA	NEGATIVE
R.B.S	5.3Mmol/L
L.F.T	NAD
CREATININE	1.3mg/dl
UREA	14mg/dl
TYPHOID	NON-REACTIVE

BLOOD PICTURE

TEST	RESULT	N.RANGE	UNIT
Haemoglobin	14.6	12-18	g/dl
White cell count	8.0	4.8-10.8	10 ⁹ /L
Red Cell Count	4.7	4.2-5.4	10 ¹² /L
PCV	39	37-47	%
MCV	85	77-95	fL
MCH	27.3	26-33	Pg
MCHC	33.7	32-36	g/dl
ESR	4	1-10	Mm/hr
Neutrophils	62	50-70	%
Lymphocytes	29	25-40	%
Monocytes	5	3-8	%
Eosinophil	3	1-4	%
Basophils	0.2	0-1	%

URINE

Macroscopy	Color	Amber
	Appearance	Clear
Urine Chemistry	Sugar	Negative
	Albumin	Negative
	S. G	1.010
	Protein	Nil
	Leucocytes	Nil
	P.H	5.0
DEPOSIT	Pus Cell	Nil
	Epithelial Cells	Nil
	Yeast Cells	Nil
	Cast	Nil
	Crystal	Nil
	Others	Nil

Note: Only accepted If Original
And not photocopy/scan
Lab In charge Sign & Stamp

CONCLUSION: MEDICALLY FIT TO WORK

SIGNED:



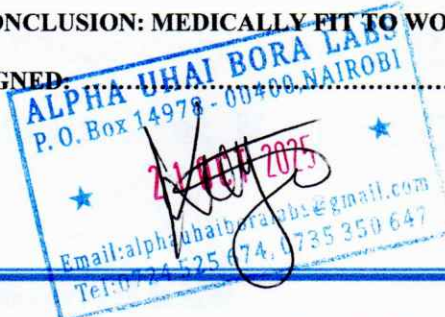

Khoja Mosque area, Opposite Westlands Stage, Email: alphauhaiboralabs@gmail.com
P.O BOX 14798-00400 Nairobi Kenya, Tel: +254735350647, +254724525674

IMENTI X-RAY SERVICES

Raiciri House, 1st Floor, Accra Road (next to Accra Hotel)
Tel: 0722-384227

Date: 21st October 2024

REPORT

Patient's Name: BENARD CHEGE GITAU

Ref by.

CHEST PA VIEW

Both lungs and costophrenic angles look clear. No pulmonary lesion is seen

Cardiac shadow looks normal in size, shape and position.

Both hila and diaphragmatic outlines look normal.

Thoracic cage and soft tissues look normal.

Conclusion: Normal Chest X-ray

