



ALPHA UHAI BORA LABS

COMPREHENSIVE MEDICAL FITNESS

September 18, 2025

Name: FREDRICK NJUGUNA NDUNGU	Age: 26 Years	Gender: MALE
Passport No/I'D: BK538003	Nationality: KENYAN	Height: 5ft 2inch
Comprehensive History	Weight: 66kg	
Past medical History	NORMAL	Skin: NORMAL
Vital Sign: Normal	Blood Pressure: 146/75mm/Hg Pr. 96B/Min	

LABORATORY TEST REPORT

Blood	
Test	RESULT
HIV TEST	NEGATIVE
HBsAg	NEGATIVE
Malaria Test	No Malaria parasite seen
HCV	NEGATIVE
HAV	NEGATIVE
VDRL/TEST/TPHA	NEGATIVE
R.B. S	5.7Mmol/L
L.F. T	NAD
CREATININE	1.2mg/dl
UREA	15mg/dl
TYPHOID	NON-REACTIVE

BLOOD PICTURE

TEST	RESULT	N. RANGE	UNIT
Hemoglobin	15.4	12-18	g/dl
White cell count	7.8	4.8-10.8	10 ⁹ /L
Red Cell Count	4.9	4.2-5.4	10 ¹² /L
PCV	43	37-47	%
MCV	81	77-95	fl
MCH	27.2	26-33	Pg
MCHC	33.8	32-36	g/dl
ESR	4	1-10	Mm/hr
Neutrophils	58	50-70	%
Lymphocytes	33	25-40	%
Monocytes	5	3-8	%
Eosinophil	2	1-4	%
Basophils	0.6	0-1	%

URINE

Macroscopy		
	Color	Amber
	Appearance	Clear
Urine Chemistry	Sugar	Negative
	Albumin	Negative
	S. G	1.030
	Protein	Nil
	leucocytes	Nil
	P.H	6.0
DEPOSIT		
	Pus Cell	Nil
	Epithelial Cells	Nil
	Yeast Cells	Nil
	Cast	Nil
	Crystal	Nil
	Bilharziasis	Negative
MICROSCOPY	HELMITHS	ABSENT
	SALMONELLA/SHIGELLA	NEGATIVE
	V.CHOLERA	ABSENT
	OVA/CYST	N/A
	RBC	ABSENT
	OTHERS	ABSENT

*Note: Only accepted If Original
And not photocopy/scan
Lab In charge Sign & Stamp*

CONCLUSION: MEDICALLY FIT TO WORK

SIGNED:



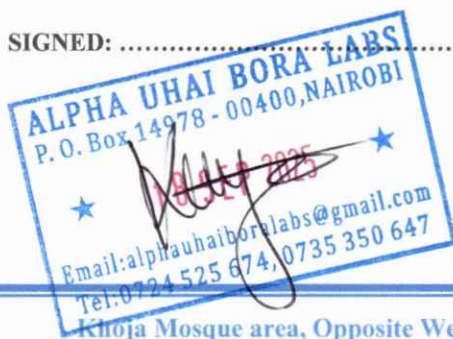

Khoja Mosque area, Opposite Westlands Stage, Email: alphauhaiboralabs@gmail.com
P.O BOX 14798-00400 Nairobi Kenya, Tel: +254735350647, +254724525674



consolidated diagnostic imaging centre

3rd floor, veteran house, Moi Avenue. P.O. BOX 26123-00100 Nairobi. Tel 0722456758, 0771852414

Email: cdiagnosticcentre1@gmail.com. Website: www.cdic.kbo.co.ke

Patient Information

Patient Name: FREDRICK
NJUGUNA
NDUNGU

DOB:

Patient ID: 9064-25

Gender: M

Study information

Study date: 18 Sep 2025, 09:45:28 EAT

Description:

Referring clinician :

REPORT

Chest Radiograph

Findings:

The cardiac size and contours are normal.

CTR is 10:28

The lung fields are well expanded and clear.

No hilar or mediastinal lesions seen.

Costophrenic and cardiophrenic angles are sharp.

Thoracic bony cage and soft tissues are normal.

CONCLUSION: Normal chest Radiograph.

Electronically signed by:

Dr Kennedy Ngoseywe
Consultant Radiologist

18 Sep 2025, 11:51:26 EAT

DR. KENNEDY NGOSEYWE
MBChB, MMED (RADIOLOGY)
P. O. Box 26123 - 00100,
NAIROBI
Tel: 020-2217505 / 0722 456 758
REG No. A5117