

PRIMETCHEE LABORATORY

Moi Avenue, The Bazaar Building, 12th Floor,

SUITE 1221/1222.

P.O BOX 9975-00200 NRB

Cell: 0791542499/0726979464

Email: primetchee@gmail.com



PRIMETCHEE
LABORATORY



PRIMETCHEE
LABORATORY

NAME: JAMES MBOGO KAMAU
SERIAL NO. 7987/25
HEIGHT: N/A

DATE: 12/9/2025
GENDER: MALE
PASSPORT NO:

INVESTIGATION DONE

- 1.HIV
2. V.D.R.L
3. HEPATITIS B SURFACE ANTIGEN
4. HEPATITIS C VIRUS
5. WIDAL TEST/SALMONELLA TYPHI
6. BLOOD SLIDE FOR MPs
7. CHEST XRAY
- 8.TB SCREENING
- 9.HAEMOGRAM

REPORT

Negative
Negative
Negative
Negative
No Malaria Parasite Seen
Normal Chest Radiogram
Negative

TEST	RESULT	N. Range	Unit		urinalysis
Haemoglobin	13.5	12-16	g/dl	Microscopy	Appearance: clear
White cell count	6.1	4-11	10 ³ /L		Colour: amber
Red cell count	5.0	4.1-5.1	10 ¹² /L		PH: 6.0
PCV	38	37-54	%		S.G: 1.005
MCV	85	80-100	fl		Leucocytes: Nil
MCH	30	26-34	Pg		Others: Nil
MCHC	33.9	31-37	g/dl	DEPOSITS	Epithelial Cells: Nil
ESR	59	1-110	Mm/hr		Cast/Crystals: Nil
NEUTROPHILS	61	50-70	%		Yeast cells: Nil
LYMPHOCYTES	35.7	20-40	%		Pus cells: Nil
MONOCYTES	7	3-8	%		Others: Nil
EOSINOPHILS	2	1-4	%		
BASOPHILS	0	0-1	%		

COMMENT: MEDICALLY FIT TO WORK

SIGNED: *Raten*





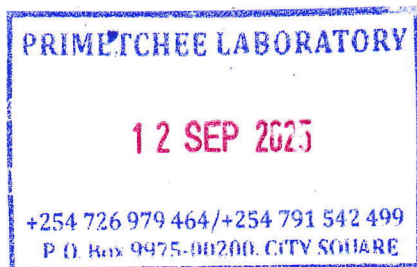

consolidated diagnostic imaging centre

3rd floor, veteran house, Moi Avenue, P.O. BOX 26123-00100 Nairobi. Tel 0722456758, 0771852414
Email: cdiagnosticcentre1@gmail.com. Website: www.cdic.kbo.co.ke

Patient Information

Patient Name: JAMES MBOGO KAMAU DOB:

Patient ID: 8876-25 Gender: M

Study information

Study date: 12 Sep 2025, 09:13:04 EAT Description:

Referring clinician :

REPORT

Chest Radiograph

Findings:

The cardiac size and contours are normal.

CTR is 12;29

The lung fields are well expanded and clear.

No hilar or mediastinal lesions seen.

Costophrenic and cardiophrenic angles are sharp.

Thoracic bony cage and soft tissues are normal.

CONCLUSION: Normal chest Radiograph.

Electronically signed by:
Dr Kennedy Ngoseywe
Consultant Radiologist

12 Sep 2025, 15:16:26 EAT

Patient management begins with accurate diagnosis

JAMES MBOGO

8876-25

M

Sep 12, 2025 09:13:04 EAT



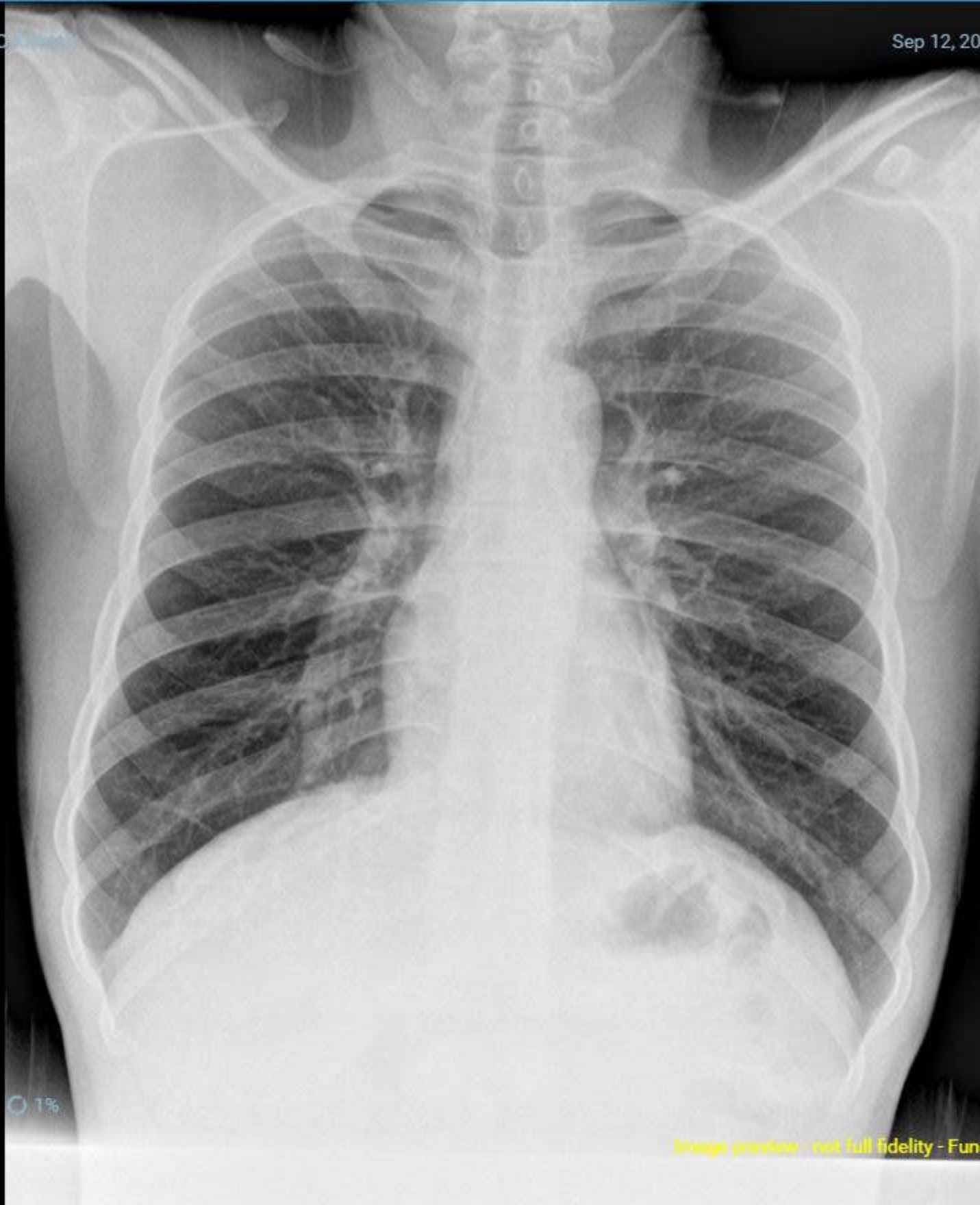

Downloading... 1%

Ser: 1
3420 x 4220

CDIC Ltd

Zoom: 21%

Image preview - not full fidelity - Functionality limited

W 255 L 128