



MANOLD MEDICAL LABORATORY SERVICES

TUMAINI HOUSE, 3RD FLOOR, Agha Khan walk

P.O. BOX 2424-00100 NAIROBI – KENYA. TEL: 0722210586/0738196805

NAME: EVANS KOOME NTHIIRI

DATE: 5TH AUG, 2025

Holder Passport/ID NO: 23580483

SERIAL NO. 554210

INVESTIGATION DONE

REPORT

1. HIV

NEGATIVE

2. V.D.R.L

NEGATIVE

3. HEPATITIS B SURFACE ANTIGEN

NEGATIVE

4. HEPATITIS C VIRUS (HCV)

NEGATIVE

5. PREGNANCY TEST

N/A

6. WIDAL TEST

NEGATIVE

7. BLOOD SLIDE

No Malaria Parasite Seen

8. CHEST X-RAY

Normal chest radiograph

9. HAEMOGRAM

Test	Results	N. Range	Unit		Urinalysis
Hemoglobin	15.3	12-18	g/dl	Microscopy	Appearance: Clear
White cell count	5.8	4.8-10.8	10 ⁹ /L		COLOUR: Amber
Red Cell Count	4.7	4.2-5.4	10 ¹² /L		PH: 6.0
PCV	45.9	37-54	%		S.G: 1.020
MCV	88	77-95	fl		Leucocytes: Nil
MCH	31	26-33	Pg		Others: Nil
MCHC	33.5	32-36	g/dl	DEPOSIT	Epithelial Cells: NIL
ESR	1	1-10	Mm/hr		Cast/Crystals: Nil
NEUTROPHILS	58	50-70	%		Yeast cells: Nil
LYMPHOCYTES	37	25-40	%		Pus Cells: Nil
MONOCYTES	3	3-8	%		Others: Nil
EOSINOPHILS	2	1-4	%		
BASOPHILS	0	0-1	%		

COMMENT: MEDICALLY FIT TO WORK.

SIGNED:

DATE: 05/08/2025





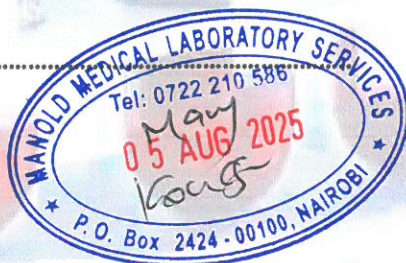

City X-Ray Services

Tumaini House, 3rd Floor, Moi Avenue (Behind KENCOM House)
P.O. Box 20930-00202, Tel: 0701 850 114, 2241105/6 NAIROBI

REPORT FORM

Name of Patient EVANS KOOME NTHIIRI 05.08.2025

Referred by DR.

CHEST(PA)

The lung fields and costo-phrenic recesses are clear

The cardiac shadow is normal in size and configuration

No mass hilar mass lesion seen

CONCLUSION

Normal Chest X-ray

DR. P. W. MAGAK/DR. A. LUKHOBA

J